Oral squamous cell carcinoma Immunohistochemical Expression of PD-L1 in Oral Epithelial Dysplasia

Eman M. Kamel¹, Ramy A. Abdelsalam², Doaa AM Esmaeil³, Azza A. El-Sisi⁴

1Demonstrator in Oral Pathology Department, Faculty of Dentistry, Mansoura University, Mansoura, Egypt
2Department of Pathology, Faculty of Medicine, Mansoura University, Mansoura, Egypt
3Department of Oral and Maxillofacial Pathology, Faculty of Oral and Dental Medicine, Mansoura University

and Sina UniversityKantra branch, Egypt. 4Department of Oral and Maxillofacial Pathology, Faculty of Oral and Dental Medicine, Mansoura University, Mansoura, Egypt.

Date of Submission: 15-12-2023

Date of Acceptance: 25-12-2023

ABSTRACT

Background:Epithelial dysplasia is the preferred term for the histopathological changes in the oral epithelium that indicate a risk of malignant transformation.Oral epithelial dysplasia (OED) is a serious condition as the affected mucosa has the potential to transform into OSCC.Propagation of lesions with dysplasiais supported by a gradual mutations and chromosomal increase in derangements in dysplastic lesions.PD-L1 is an anti-apoptotic marker through the axis PD1/ PDL1. In the tumor microenvironment, expression of PD-L1 on tumor cells leads to its engagement with PD-1 of T cells creating T cell dysfunction, exhaustion, and neutralization.

Objective: The main purpose of this study is to study the varied expression of PDL-1 in squamous epithelial malignancy in oral epithelial dysplasia and to investigate the different clinic-pathological data of OED.

Material and methods:Routine hematoxylin and eosin staining on 10 archival blocks of OED to verify the diagnosis.Immunohistochemical staining was also used to analyze the expression of PD-L1 in these cases.

Results: The immunopositivity of PD-L1 was in 70% of the OED and negative observation in only three cases (30%) of this group. Weak positive reaction of PD-L1 in the 70% of with no statistically significant in this group.

Conclusion: The biological behavior and the prognostic significance of OEDcannot be predicted from the expression of PD-L1. Therefore, further investigations should be made.

I. INTRODUCTION

The term epithelial dysplasia is applied to a lesion in which part or full thickness of the epithelium is replaced by cells showing varying degrees of cellular atypia(Tilakaratne et al. 2019). Epithelial dysplasia describes histological changes only and has no clinical morphological equivalent (Odell et al. 2021). Recognition of dysplasia initially depended on identifying individual features of cytological atypia. Increasingly, architectural changes have been accepted as features of dysplasia, reflecting that malignant transformation may occur that shows minimal cytological abnormality. Nowadays, the most widely used grading system is the World Health Organization (WHO) classification system that subdivided OED into three categories: mild, moderate, and severe dysplasia (Khoury, Sultan, and Sultan 2022).

.....

The successful survival and proliferation of dysplastic cells involve the escape of cancer cells from immune surveillance(Alemohammad et al. 2022).Immune tolerance is mediated by inhibitory signaling pathways called immune checkpoints. One of the most important immunologic checkpoints is the axis PD1/ PDL1 representing the binding of PD-1 (programmed death 1) expressed by T cells to its ligand PD-L1 highly expressed by dysplastic cells (Zandberg and Strome 2014). In the tumor microenvironment, PD-1 and its ligand PD-L1 perform a vital role in tumor progression and survival by escaping tumorneutralizing immune surveillance. The engagement of PD-L1 with PD-1 of T cells creates T cell dysfunction, exhaustion, neutralization, interleukin-10 (IL10) production in a tumor mass (Dong et al. 2018).

Objectives

The present work aimed at studying the varied expression of PDL-1 in squamous epithelial malignancy inoral epithelial dysplasia and to investigate the different clinic-pathological data of OED.

DOI: 10.35629/5252-0506383390 | Impact Factorvalue 6.18| ISO 9001: 2008 Certified Journal Page 383

MATERIAL AND METHODS:

II.
Tissues:

The present work is 10formalin-fixed paraffin sections of grades of OED collected from the archival files of the Oral Pathology Department, Faculty of Dentistry and Oncology Center Unit, Faculty of Medicine, Mansoura University.

Immunohistochemical marker:

Programmed cell death ligand - 1 (PD-L1), Provided as a vial containing 7 ml of ready-to-use, Rabbit Monoclonal Antibody. Germany cert. by TÜV Rheinland, Group EN ISO 13485:2016 & ISO 9001:201

Methods:

- -Demographic as well as clinical data of all studied cases were collected from the recorded patients' reports regarding age, gender, site, and pain.
- -Routine hematoxylin and eosin stainingto regard the grade of dysplasia.
- -Immunohistochemical staining with the PD-L1 antibodywas also used to analyze the expression of iton these cases.

Evaluation and scoring of immunohistochemical reaction:

Through microscopic examination, a brown positive cytoplasmic reaction was seen in normal tonsil, which was used as a positive control of PD-L1. A positive reaction was detected among current study subjects in the cell membrane and/or cytoplasmic staining.Immunohistochemically stained sections were interpreted independently by two of the authors by scanning the slides under an Olympus light microscope (CX31) at 200x

magnification. For each IH section, three fields rich in lesional cells were selected to perform a semiquantitative evaluation for both variable staining intensity as well as proportion of immunoreactive cells.

Then the sum of the percentage of stained cells and intensity scores were calculated and categorized as the final score for each case as follows:

Absence of staining: 0.

Weak staining: 1-3.

Strong staining: 4-7.

Statistical analysis and data interpretation:

Qualitative data were described using numbers and percentages. Quantitative data were described using mean \pm Standard deviation for normally distributed data after testing normality using Shapiro Wilk test. The significance of the obtained results was judged at the ≤ 0.05 level (p-value).

Monte Carlo tests were used to compare qualitative data in the group as appropriate.

III. RESULTS:

1-Clinical results and Histopathological results:

The mean age among this group is 46.40 while a male predilection was more encountered among the OED group. The cheek and tongue were the most affected sites in the current studied cases. About pain, almost of the cases were reported as painless lesions.

According to the grading system of dysplasia (Muller and Tilakaratne 2022), three grades were encountered in the OED group; mild (50%), moderate (30%), and severe (20%) (Table 1.figure 1,2,3).

Table (1): Clinical and histopathological data of the studied groups:

	Dysplasia
	n=10 (%)
Age/years	46.40±15.03
mean±SD	
Sex	
Male	6(60)
Female	4(40)
Site	
Cheek	3(30)
Mandible	1(10)
Palate	2(20)
Tongue	4(40)
Pain	
absent	6(60)
present	4(40)
Grade of Dysplasia	

Volume 5, Issue 6, Nov-Dec 2023 pp 383-390 www.ijdmsrjournal.com ISSN: 2582-6018

Mild	5(50)
Moderate	3(30)
Severe	2(20)

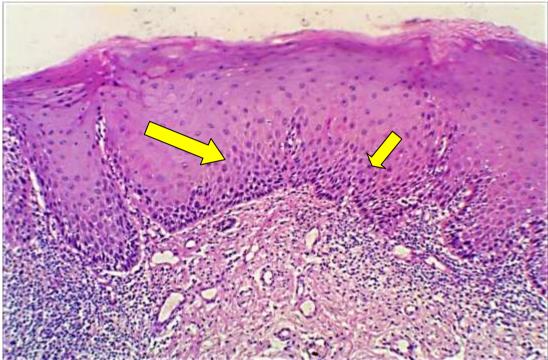

Figure (1): A photomicrograph of mild dysplasia showing loss of polarity, hyperchromatism in thenuclei of prickle cells of the suprabasilar epithelium (yellow arrow). H&E stain100x.

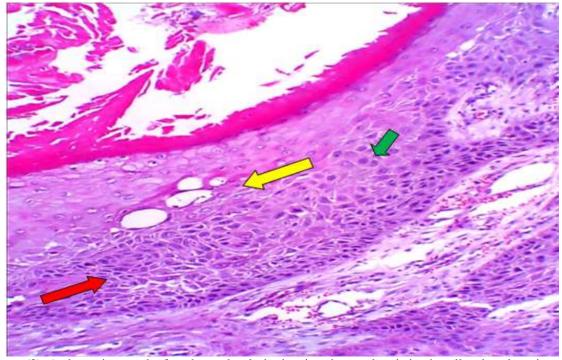

Figure (2): A photomicrograph of moderate dysplasia showing abnormal variation in cell and nuclear size and shape (red arrow) and loss of epithelial cell cohesion (yellow arrow) and increased nuclear-cytoplasmic ratio (green arrow) H&E 200x.

DOI: 10.35629/5252-0506383390

Volume 5, Issue 6, Nov-Dec 2023 pp 383-390 www.ijdmsrjournal.com ISSN: 2582-6018

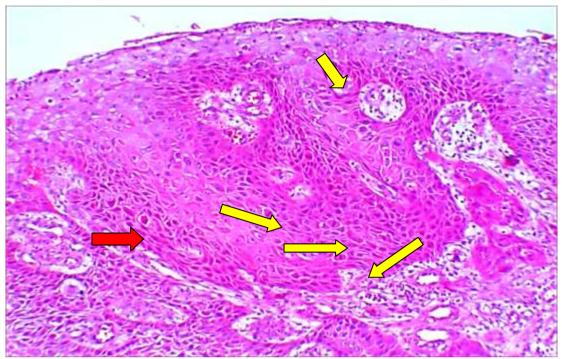

Figure (3): A photomicrograph of severe dysplasia showing pleomorphism (red arrow), increased number of mitotic figures (yellow arrow). H&E 200x.

2- Immunohistochemical Results

PD-L1 expression in grades of epithelial dysplasia: immunoreactivity Positive encountered in seven out of the 10 cases forming the dysplasia group. The reaction score was generally weak, distributed as two in the mild (50%) two in the moderate (66.7%), and three in the severe (100%) grades. The difference between the grades was insignificant.PD-L1 expression was

represented as a cytoplasmic reaction located in the basal and suprabasal layer in the mild dysplasia grade, figures 4&5. In moderate dysplasia cases, PD-L1 expression was detected in the basal layer until half the thickness of the epithelium, figure 6. In severe dysplasia, PD-L1 expression was shown in the whole epithelium passing the midpoint of the thickness, Figure 7.

Table 2: Comparison of IH expression score among different grades of dysplasia

IH expression code	Grade of Dysplasia	Test of significance		
	Mild N=4(%)	Moderate N=3(%)	Severe N=3(%)	
absent weak	2(50) 2(50)	1(33.3) 2(66.7)	0 3(100)	p=0.356

Used test: Monte Carlo test, significant where $P \le 0.05$

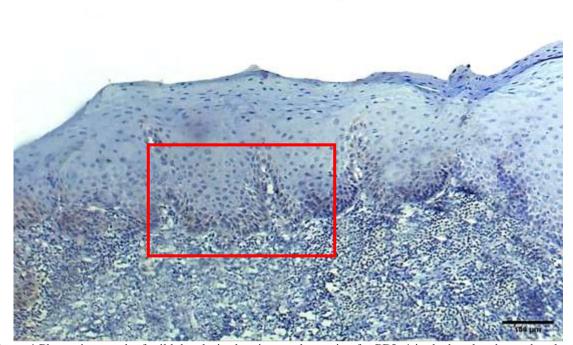

Figure 4:Photomicrograph of mild dysplasia showing weak reaction for PDL-1 in the basal and suprabasal cells (DABx100).

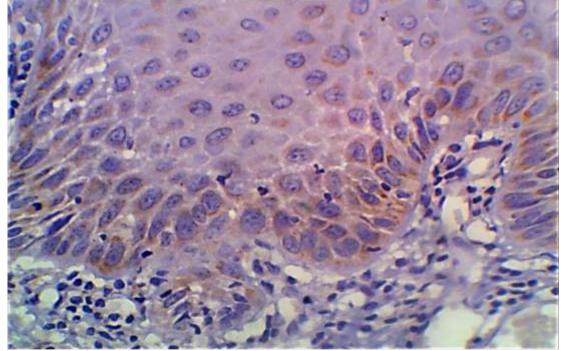

Figure 5: Higher magnification of basal cells of the previous case showing weak PDL-1 expression in the basal and suprabasal cells (DABx400).



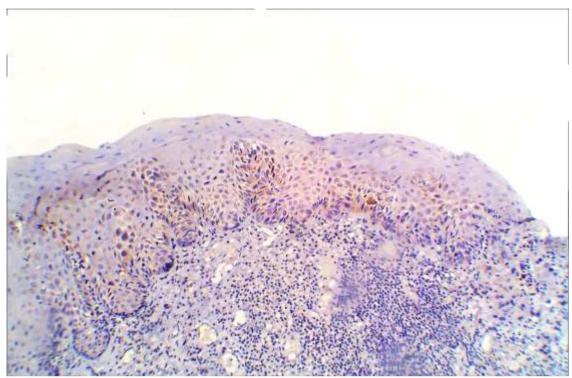

Figure 6: Photomicrograph of moderate dysplasia showing weak reaction in the epithelial cells (DABx100).

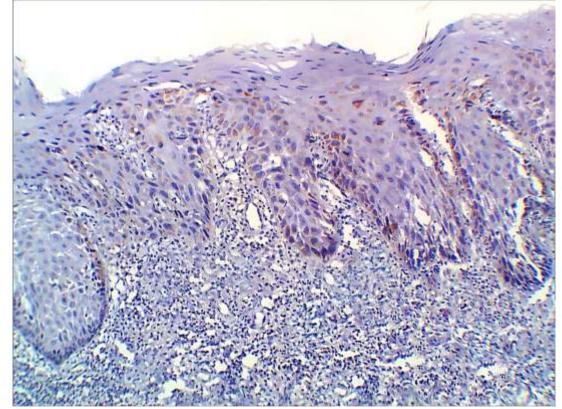

Figure 7: Photomicrograph of severe dysplasia showing weak reaction in the epithelial cells (DABx200).

DISCUSSION:

Regarding age, OED showed a wide age ranging between 16 to 63 years, with a mean of

46.40, which was in harmony with previous studies (Singh et al. 2020). About gender, OED showed a higher incidence in males than females, and this



Volume 5, Issue 6, Nov-Dec 2023 pp 383-390 www.ijdmsrjournal.com ISSN: 2582-6018

was in harmony with a previous study by (Singh et al. 2020), butwas contradictory to another investigator that showed OED was more common among women(Ellonen et al. 2023). This might be referred to the increased intensity of bad habits among them.

As regards the site, OEDwas located mainly in the tongue followed by the buccal mucosa and then the palate, this was in agreement with (Ellonen et al. 2023), while, the buccal mucosa was the predominant site in another study made by (Singh et al. 2020).

Regarding pain, almost half of the OED cases were painless, this was in agreement with (Viet et al. 2011).

According to the histological grade of OED, mild dysplasia was more frequently observed than moderate and severe dysplasia, which is in agreement with (Kierce et al. 2021).

Throughout the examination of cases of OED, PD-L1 positive immunoreactivity was in 70% of the OED and negative observation in only three cases (30%) of this group.

dysplasia In most cases, low immunoreactivity of PD-L1 was detected, which appeared in basal and parabasal, and spinous layers of the dysplastic epithelium whereas the other cases showed negative reactions. These findings were in concordance with a study performed by (Dave, Ali, and Magalhaes 2020) and (Pakkanen et al. 2022) who reported that PD-L1 is expressed in dysplastic lesions. Contradictory findings were reported by (Saeed et al. 2022) those who found that the majority of cases of dysplastic lesions were negative reactions. This might be referred to the small sample employed in the study.

V. CONCLUSION:

The current work was conducted to highlight the relation of PD-L1 protein with dysplastic epithelium. The study demonstrated that PD-L1 was as low reaction in all grades of dysplasia. So, PD-L1 staining is not efficient and not easy to perform for routine purposes and dose not help in determining the prognosis OED.

REFERENCE

Alemohammad, Hajar, Basira Najafzadeh, [1]. Zahra Asadzadeh, Amir Baghbanzadeh, Farid Ghorbaninezhad, Arezoo Najafzadeh, Hossein Safarpour, Renato Bernardini, Oronzo Brunetti. and Margherita Sonnessa. 2022. "The Importance of Immune Checkpoints in Immune Monitoring: A Future Paradigm

- Shift in the Treatment of Cancer." Biomedicine & Pharmacotherapy 146: 112516.
- [2]. Dave, Kanan, Aiman Ali, and Marco Magalhaes. 2020. "Increased Expression of PD-1 and PD-L1 in Oral Lesions Progressing to Oral Squamous Cell Carcinoma: A Pilot Study." Scientific Reports 10 (1): 1–11.
- [3]. Dong, Peixin, Ying Xiong, Junming Yue, Sharon J B Hanley, and Hidemichi Watari. 2018. "Tumor-Intrinsic PD-L1 Signaling in Cancer Initiation, Development and Treatment: Beyond Immune Evasion." Frontiers in Oncology 8: 386.
- [4]. Ellonen, Riikka, Auli Suominen, Jetta Kelppe, Jaana Willberg, Jaana Rautava, and Hanna Laine. 2023. "Histopathological Findings of Oral Epithelial Dysplasias and Their Relation to Malignant Transformation." Cancer Treatment and Research Communications 34: 100664.
- [5]. Khoury, Zaid H, Mohamed Sultan, and Ahmed S Sultan. 2022. "Oral Epithelial Dysplasia Grading Systems: A Systematic Review & Meta-Analysis." International Journal of Surgical Pathology 30 (5): 499– 511.
- [6]. Kierce, Justin, Yuliang Shi, Hagen Klieb, Nick Blanas, Wei Xu, and Marco Magalhaes. 2021. "Identification of Specific Clinical Risk Factors Associated with the Malignant Transformation of Oral Epithelial Dysplasia." Head & Neck 43 (11): 3552–61.
- [7]. Muller, Susan, and Wanninayake M Tilakaratne. 2022. "Update from the 5th Edition of the World Health Organization Classification of Head and Neck Tumors: Tumours of the Oral Cavity and Mobile Tongue." Head and Neck Pathology 16 (1): 54–62.
- [8]. Odell, Edward, Omar Kujan, Saman Warnakulasuriya, and Philip Sloan. 2021. "Oral Epithelial Dysplasia: Recognition, Grading and Clinical Significance." Oral Diseases 27 (8): 1947–76.
- [9]. Pakkanen, Emma, David Kalfert, Maarit Ahtiainen, Marie Ludvíková, Teijo Kuopio, and Ivana Kholová. 2022. "PD-L1 and PD-1 Expression in Thyroid Follicular Epithelial Dysplasia: Hashimoto Thyroiditis Related Atypia and Potential Papillary Carcinoma Precursor." Apmis 130 (5): 276–83.



Volume 5, Issue 6, Nov-Dec 2023 pp 383-390 www.ijdmsrjournal.com ISSN: 2582-6018

- [10]. Saeed, Saleha, Fozia Rauf, Fatima Iqbal, Abbas Saleem Khan, Amara Hayat Khan, and Rabia Alamgeer. 2022. "Comparison of PD-L1 Expression in Oral Squamous Cell Carcinoma and Premalignant Lesions of Oral Cavity." Asian Pacific Journal of Cancer Prevention: APJCP 23 (12): 4039.
- [11]. Singh, Shruti, Jaya Singh, Shaleen Chandra, and Fahad Mansoor Samadi. 2020. "Prevalence of Oral Cancer and Oral Epithelial Dysplasia among North Indian Population: A Retrospective Institutional Study." Journal of Oral and Maxillofacial Pathology: JOMFP 24 (1): 87.
- [12]. Tilakaratne, Wanninayake M, Primali R Jayasooriya, Nadeena S Jayasuriya, and

- Rohana Kumara De Silva. 2019. "Oral Epithelial Dysplasia: Causes, Quantification, Prognosis, and Management Challenges." Periodontology 2000 80 (1): 126–47.
- [13]. Viet, Chi T, Yi Ye, Dongmin Dang, David K Lam, Stacy Achdjian, Jianan Zhang, and Brian L Schmidt. 2011. "Re-Expression of the Methylated EDNRB Gene in Oral Squamous Cell Carcinoma Attenuates Cancer-Induced Pain." PAIN® 152 (10): 2323–32.
- [14]. Zandberg, Dan P, and Scott E Strome. 2014. "The Role of the PD-L1: PD-1 Pathway in Squamous Cell Carcinoma of the Head and Neck." Oral Oncology 50 (7): 627–32.

DOI: 10.35629/5252-0506383390 | Impact Factorvalue 6.18| ISO 9001: 2008 Certified Journal | Page 390