

# Rare case of Aneurysmal bone cyst of the head

Dr.Bhojani priyaben lalji, Dr. Preeti Jhaveri

2<sup>nd</sup> year resident of pathology, NHL medical collage, ahembadabad, Gujarat Associate professor of pathology department,NHL medical collage, ahembadabad.

Date of Submission: 10-08-2023

Date of Acceptance: 20-08-2023

#### **ABSTRACT:**

Aneurysmal bone cyst(ABC)is a benign locally aggressive lytic lesion which have multicystic mass, contain hemorrhagic fluid which is separated by septa, usually involve metaphyseal region of long tubular bones. ABC are extremely rare in the head and neck region. A case of 11-year-old female with right temporo-parietal bony swelling, which is painful and gradually increasing in nature. By the help of clinical history, radiological investigation and pathological examination ABC was diagnosed. **Keyword**: Head aneurysmal bone cyst, histology

\_\_\_\_\_

### I. INTRODUCTION:

Acase report of aneurysmal bone cystof the temporo-parietal lobe of the skull. This lesion is rare in head and neck region.

**Case report:**A11-year-old female is present with new,fixed nodule, with tenderness on her right temporal scalp region. The nodule size was  $9 \times 9 \text{ cm}$ , and is growing rapidly from last 8 months. Ocular examination, CSF examination, EEG of brain and blood investigations are normal. On physical examination the size of the swelling was about the size of tennisball and was painful in nature.

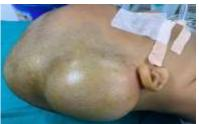

Figure:1 – Boney swelling on the head.

**Radiological findings**: On CT scan examination it shows blowout appearance with expanding in extracranially.The lesion was multiloculated, containing multiple cysts, of 2 to 8 mm of size, delimitated by strongly enhancing septations. No solid nodule was detected.

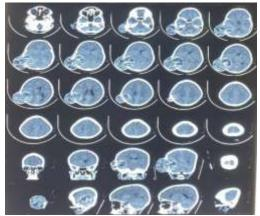

Figure – 2 :CT scan showing well delined lytic lesion , thin rim of reactive bone and fluid filled level is visible.

On gross examination of specimen: Specimen consist of one whitish brownish globular tissue portion attached with crescent shape bony portion. Globular tissue portion measuring  $8 \times 8 \times 5$  cm, crescent bony portion measuring  $9.5 \times 2$  cm in aggregate. On cut section of globular tissue portion hemorrhagic fluid came out and multiloculated cystic areas are identified. Randomly sections are taken from globular tissue portion and crescent portion.



International Journal Dental and Medical Sciences Research Volume 5, Issue 4, July-Aug 2023 pp 456-458 www.ijdmsrjournal.com ISSN: 2582-6018

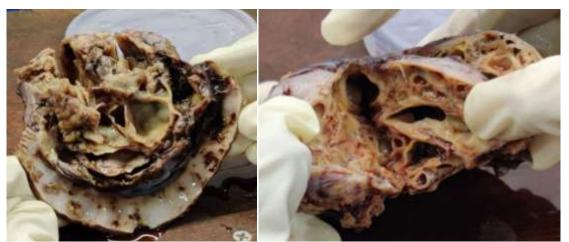

Figure:3 Gross section of cyst showing multiple septa filled with hemorrhagic fluid.

**On microscopic examination**: Sections reveal solid fibroblastic stroma and cystic spaces filled by blood.Multiloculated cysts separated bycellular septa containing fibroblast, giant cells and woven bone. Fibroblastic stroma also contains bulging

blood vessels, histiocytes, foamy macrophages and osteoclast like giant cells. Reactive bone formation and focally calcified matrix is present. Few mitosis are present. No atypical cytological atypia is seen.

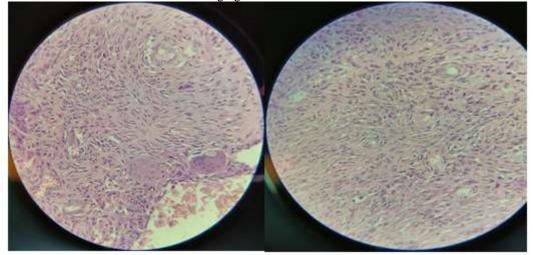

Figure:4 -Cysts and giant cells

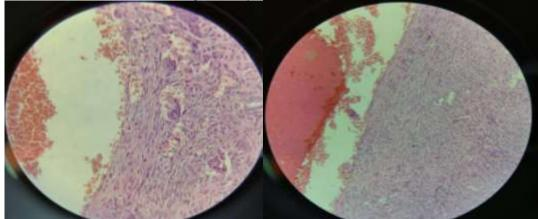

Figure:5 - Multiple cystic spaces , Blood filled cysts, Cyst wall and giant cells



## **II. DISCUSSION:**

Aneurysmal bone cyst is benign, locally destructive multiloculate blood filled cystic lesion of bone. It is classified as an osteoclastic giant cell rich tumor (WHO 2020).It can be primary or secondary lesion of bone which have more local recurrence rate. Essential features for diagnosis of ABC are Molecular rearrangement of USP6 gene (Only in primary form not seen in secondary lesion), histology- cystic wall composed of fibroblasts, osteoclastic giant cells and woven bone, Imaging show multiloculated lesion with fluid levels(best seen in MRI).Ratiofor distribution is equally in male and female. Seen more commonly in younger age and peak incidence in second decade at broad skeletal-metaphyseal region of long tubular bones, most commonly the femur, tibia and humerus, posterior elements of vertebrae with rarely seen in head and neck region. ABC has regional feature like pain, swelling, pathological fracture and sometimes locally compression symptoms are seen. Treatment of ABC are sclerotherapy curettage, percutaneous with doxycycline,arterial embolization and steroid injection. Grossly variable size with multiloculated, hemorrhagic lesion, spongy, irregular sharply demarcated borders with thin shell of reactive bone. In frozen section of ABC fibroblast-like stromal cells, osteoclast like giant cells, reactive woven bone and mitotic activity typically are present.Microscopicallymultiloculated cystic lesion filled with blood which is separated by cellular septa (Containing fibroblast, giant cells and woven bone).In molecular study USP6 gene rearrangement (primary) is seen. Myositis ossification, nodular fasciitis is differential diagnosis for USP6 gene positivity. Secondary aneurysmal bone cyst has lack of USP6 gene rearrangement. Secondary ABC more common in giant cell tumor of bone, chondroblastoma, fibrous dysplasia, osteoma and osteosarcomas.

### REFERENCES

- Rosenberg, AE, Nielsen, GP, Fletcher, JA. Aneurysmal bone cyst. In: Fletcher, CDM, Unni, KK, Mertens, F, eds. World Health Organization Classification of Tumours. Pathology and Genetics of Tumours of Soft Tissue and Bone.
- [2]. Hamilton, HB, Voorhies, RM. Tumours of the skull. In: Wilkins, RH, Rengachary, SS, eds. Neurosurgery. New York:

- [3]. Barnes, L. Surgical Pathology of the Head and Neck. New York: Marcel Dekker, 2001
- [4]. Kaffe, I, Naor, H, Calderon, S, Buchner, A . Radiological and clinical features of aneurysmal bone cyst of the jaws.
- [5]. Nielsen, GP, Fletcher, CDM, Smith, MA, Rybak, L, Rosenberg, A. Soft tissue aneurysmal bone cyst: a clinicopathologic study of five cases. Am J Surg Pathol 2002;26:64–
- [6]. Struthers, PJ, Shear, M. Aneurysmal bone cyst of the jaws. I. Clinicopathological features. Int J Oral Surg 1984;13
- [7]. Szendroi, M, Cser, I, Konya, A, Renyi-Vamos, A. Aneurysmal bone cyst: a review of 52 primary and 16 secondary cases. Arch Orthop Trauma Surg 1992;111:318–22
- [8]. Marcove, RC, Sheth, DS, Takemoto, S, H ealey, JH. The treatment of aneurysmal bone cyst. Clin Orthop 1995;311:157– 63Google Scholar
- [9]. Brindley, GW, Greene, JF Jr, Frankel, LS. Case reports: malignant transformation of aneurysmal bone cysts. Clin Orthop Relat Res 2005;438:282–7<u>CrossRefGoogle</u> <u>ScholarPubMed</u>