



A Retrospective Study of Bilateral pneumothorax in Neonates at A Tertiary Care Centre.

Dr. Y Manikiran Reddy¹ Dr. Jayashree Jadhav² Dr. (Col). D.Y. Shrikhande³

1 Pediatric resident 2 Professor, Department of Pediatrics 3 HOD & Professor, Department of Pediatrics.
Corresponding author: Dr. Y Manikiran Reddy

Date of Submission: 15-09-2020

Date of Acceptance: 29-09-2020

ABSTRACT: Pneumothorax is defined as air or gas in the pleural cavity, which can impair oxygenation and/or ventilation. Neonatal pneumothoraces are associated with high mortality. Prompt recognition to minimize its complications is paramount for the outcome of these babies.

Keywords: Neonatal pneumothorax, respiratory distress, mechanical ventilation.

I. INTRODUCTION:

Pneumothorax is the dissection of air into pleural space thus sufficient occupation of air can cause tension pneumothorax^[1]. Although sometimes asymptomatic, it can cause acute deterioration of the neonate. Pneumothorax is more frequent in neonatal period than any other time in life^[2].

Incidence and risk factors: Asymptomatic Pneumothorax usually unilateral is estimated to occur in 1-2% of all newborns infants. Symptomatic occurs in 0.08% all live births and 5% to 7% in infants with birth weight less than 1500g^[3]. Incidence of pneumothorax increases in infants who received assisted ventilation of NFV and IPPV; lung disease such as Meconium aspiration syndrome, respiratory distress and in infants with urinary tract anomalies such as oligohydramnios^[3,4].

II. PATHOPHYSIOLOGY:

most of the causes of Pneumothorax are over distension resulting alveolar rupture. Alveolar over distension can occur with positive pressure ventilation during neonatal resuscitation with ball valve phenomenon that results from aspiration (classically Meconium) and bronchial destruction. Pneumothorax associated with pulmonary hyperplasia is common and tends to occur during 1st few hours after birth and is caused by reduced Alveolar surface area and poorly compliant lungs. Tension Pneumothorax occurs if an accumulation of air within the pleural space is sufficient to elevate intrapleural pressure above atmospheric pressure.^[4]

III. MATERIALS AND METHODS:

a retrospective case series study was carried at Pravara institute of Medical sciences, Loni from November 2019 to August 2020 to know morbidity and mortality associated with B/L pneumothorax; their outcome and to know better mode of O₂ therapy. It included all the neonates admitted to our hospital with respiratory distress whereas babies presenting with unilateral pneumothorax were excluded.

Caseseries:

Case1:

G5P3L1 D1 A1/ full term/ LSCS (fetal distress)/2kg/SGA/delayed cry/ meconium stained liquor (thick). Baby has been resuscitated and intubated and kept on BIPAP mode as there was no spontaneous respiration. At 6 hours of life, baby was not maintaining saturation and distress also increased, so DOPE test was done which came out to be positive with transillumination on right side. ICD tube inserted after confirming pneumothorax with x-ray followed by which baby had repeated episodes of posturing in between to which phenytoin and phenobarbitone was administered and the distress reduced. After 12 hours, baby developed pneumothorax on left side for which again ICD was inserted on left side. Later baby developed complications of HIE due to which it could not survive.

Case 2:

Primi/34 week preterm/LSCS/oligohydramnios/2 kg/cried immediately was admitted due to prematurity and respiratory distress and was kept on cPAP for respiratory support. Baby developed sub costal and intercostals retractions along with audible grunting & nasal flaring. X-ray was suggestive of B/L pneumothorax and hence, ICD tube was inserted on both sides along with broad spectrum antibiotics. Baby was ventilated as spo2 was not maintained. Baby died due to sepsis.



Case 3:

Primi gravid/full term/ LSCS due to non-progression of labour/cried immediately/male/birth weight 3.1kgwith PV leak more than 18 hours admitted with % respiratory distress and was kept on CPAP as sub costal and intercostals retractions were seen. There was deterioration of the patients condition following which X-ray was done which was suggestive of extensive bilateral pneumonia for which baby was started on oxygen therapy by CPAP and antibiotics. Transilluminationtest was positive on left side and ICD was inserted. By evening baby developed Pneumothorax on other side also which was also relieved by ICD insertion. Antibiotics were upgraded and ICD was removed on 3rd day and baby was discharged on 14th day of life.

Case 4:

Primi/Preterm (34 weeks)/ vertex vaginal/ Male/ Birth weight of 2.1 kg was admitted with respiratory distress and was kept on CPAP and started on antibiotics as X-ray was suggestive of Congenital Pneumonia. Distress did not settle even after 10 hours of life so transillumination was done which was bilaterally positive and x-ray confirmed bilateral pneumothorax. Pneumothorax was treated by inserting ICD on both sides. Soon pneumothorax got resolved and baby was discharged on 14 the day of life.

Case 5:

Baby was operated on 2nd day of life for tracheoeshophageal fistula under general anaesthesia and extubated and shifted to NICU. Initially baby was taken on oxygen therapy by hood box but later on baby developed distress and hence it was given oxygen therapy by PEEP. Few minutes after this baby developed spontaneous B/L Pneumothorax and ICD was inserted along with empirical treatment with antibiotics, later on baby expired due to TEF related complications.

Case 6:

Primigravida/ near term (36 week)/ Male/LSCS / birth weight 2.1 kg / delayed cry was admitted with respiratory distress. After delivery baby has been resuscitated and kept on BIPAP mode of ventilator. After 6 hours of life there was an episode of desaturation and distress has been increased. Transilluminationwas positive i.e B/L Pneumothorax and B/L ICD was placed. Baby got recovered from Pneumothorax and got discharged on 15th day of life.

IV. RESULTS:

Six neonates diagnosed radiologically with pneumothoraces were considered for the study, in which male preponderance was found, with birth weight ranging from 1.8kgs to 3.1kgs with a mean of 2.183kgs. The term to preterm ratio came to around 2:4 with majority of delivered via low section caesarean section. Out of the total babies ventilated, 25% survived whereas in non-ventilated babies 100% survival was found.

The pneumothoraces which were predominantly of bilateral in occurrence was considered for the study. Primary etiology included pneumonia, hypoxic-ischemic encephalopathy, meconium aspiration syndrome, and spontaneous pneumothoraces. All the pneumothorax were bilateral pneumothorax with etiology including pneumonia(33%), post-resuscitation and Meconium aspiration syndrome (33%); Spontaneous with renal anomalies(16.6%), Post-operated case of trachea-oesophageal fistula (16.6%). Survival rate 50% according to our study.

The incidence of neonatal pneumothoraces was 2.4/1000 births in our study compared to 2.5/1000 in the Omani study, 10-15/1000 in Denmark, 10-20/1000 in Turkey, and 6.3/1000 from Vermont Oxford Group. Mortality was 50% determined mainly by the primary etiology and other comorbid conditions.

Table 1: Tabulated details of the cases of pneumothorax along with risk factors and outcome.

IPD	Gravida	Gestation	Type of delivery	sex	weight	Risk factors	ventilated	CPA P	Outcome
1883 220	G5	Full term(38w k)	LSCS	M	2kg	Fetal distress Meconium aspiration Ventilation	yes	No	expired



3617 19	G1	Preterm (31wk)	LSCS	M	2kg	Oligohydramn ious. Prematurity Respiratory distress Ventilator	yes	yes	expired
1928 820	G1	Full term(40w k)	LSCS	M	3.1kg	Respiratory distress with pneumonia	no	yes	survived
1988 320	G1	Preterm (34wk)	Vaginal	M	2.1kg	Respiratory distress with pneumonia	no	yes	Survived
1016 120	G1	Preterm (35wk)	LSCS	F	1.8kg	Respiratory distress Post operated TEF	yes	yes	Expired
1819 020	G1	Near term	LSCS	M	2.1kg	Post resuscitation Birth asphyxia	yes	yes	survived

With our study we get to know that Risk factors like positive pressure ventilation; meconium aspiration syndrome; post resuscitation has high mortality than Pneumonia.

V. DISCUSSION:

Intensive care treatment modalities have become increasingly dependent on positive pressure ventilation; central venous catheter placement and other causes that are potentially induce iatrogenic pneumothorax [4]. It is relatively common among neonates who have variety of lung disease such as meconium aspiration; lung hypoplasia; disorders of reduced amniotic fluid volume such as renal agenesis and decreased breathing movements like neuromuscular disease; oligohydramnios [5,6].

Neonatal Pneumothorax is a major cause of acquired displacement of heart .It is relatively more common in preterm especially if they are ventilated although recent advances in ventilatory management of preterms seem to have reduced

incidence. Most small Pneumothorax resolve spontaneously; but larger and tension Pneumothorax require evacuation of the air in pleural cavity [6,7,8]. Bilateral Pneumothorax is very rare. Usually present with distress should be detected and treated promptly. In our study those who were on CPAP recovered slowly and who were ventilated had poor outcome. Thus Positive pressure ventilation is a risk factor.

VI. CONCLUSION:

1. Bilateral pneumothorax associated with high mortality. But considering our study, we can reduce mortality with prompt management in case of pneumonia and post resuscitation.
2. Double oxygen therapy by hood box is a better mode of oxygen therapy than mechanical ventilation or CPAP in case of pneumothorax.
3. Pneumothorax as a post-operative complication of trachea-oesophageal fistula has poor prognosis.

Figures:A- Chest X-ray showing air in the pleural space s/o Bilateral pneumothorax.
B- Post ICD insertion Chest X-ray. **C-** Clinical picture showing Double ICD tubes
D- Clinical sign of trans-illumination positive seen in B/L pneumothorax



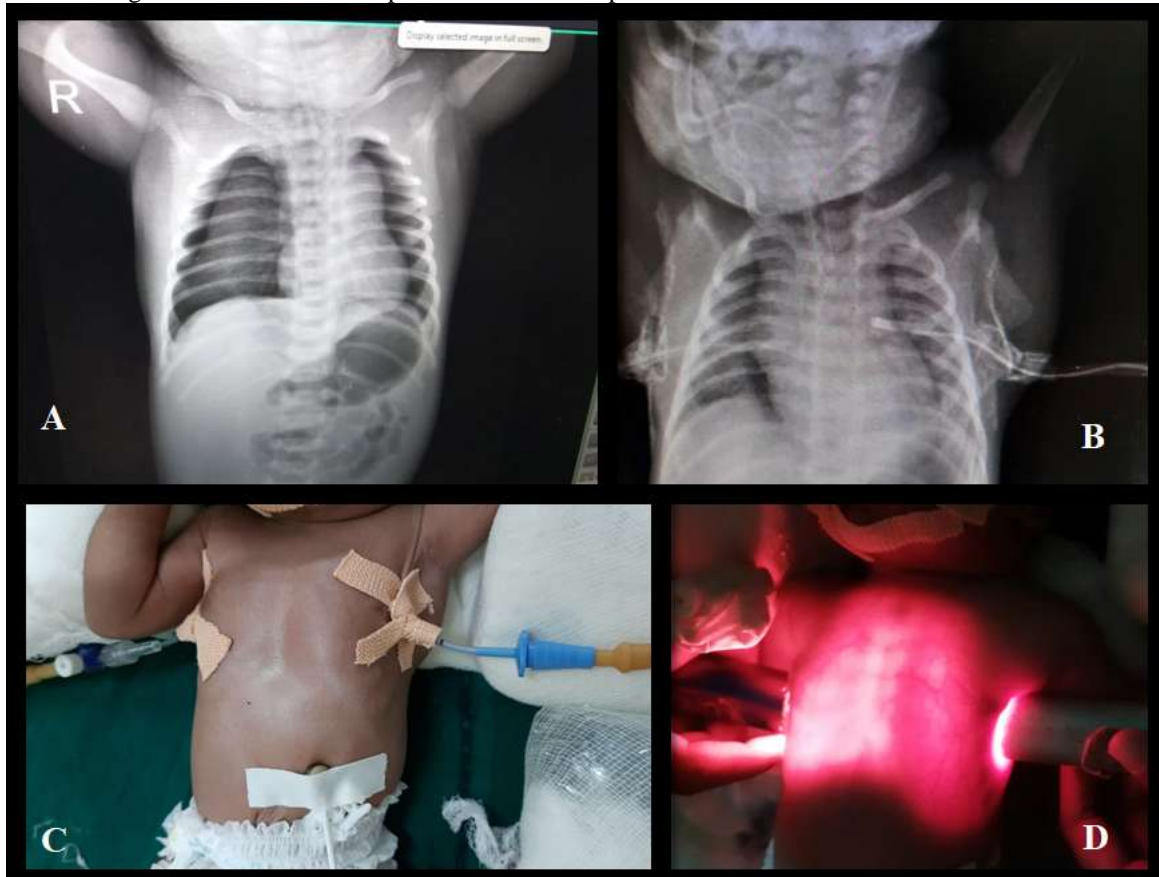

REFERENCES:

- [1]. Leigh-Smith S, Davies G. Tension pneumothorax: eyes may be more diagnostic than ears. *Emerg Med J* 2003 Sep; 20(5):495-496.
- [2]. Trevisanuto D, Doglioni N, Ferrarese P, et al. Neonatal pneumothorax: comparison between neonatal transfers and inborn infants. *J PerinatMed* 2005; 33(5):449-54.
- [3]. Fanaroff AA, Stoll BJ, Wright LL, et al. Trends in neonatal morbidity and mortality for very low birth weight infants. *Am J Obstet Gynecol* 2007; 196(2):e1-e8
- [4]. Horbar JD, Carpenter JH, Buzas J, et al. Collaborative quality improvement to promote evidence based surfactant for preterm infants: a cluster randomized trial. *BMJ* 2004; 329 (7473):1004.
- [5]. Nelson international 21st edition , chapter 122, article 122.14 extrapulmonaryairleaks.
- [6]. Singh SA, Amin H. Familial spontaneous pneumothorax in neonates. *Indian J Pediatr* 2005 (May;72(5):445-447.
- [7]. Carey B. Neonatal air leaks: pneumothorax, pneumo mediastinum, pulmonary interstitial emphysema, pneumo pericardium. *Neonatal Netw* 1999 Dec; 18(8):81-84.
- [8]. Esme H, Doğru O, Eren S, Korkmaz M, Solak O. The factors affecting persistent pneumothorax and mortality in neonatal pneumothorax. *Turk J Pediatr* 2008 May-Jun;50(3):242-246.
- [9]. Holloway VJ, Harris JK. Spontaneous pneumothorax: is it under tension? *J AccidEmerg Med* 2000May; 17(3):222-223.